EEG



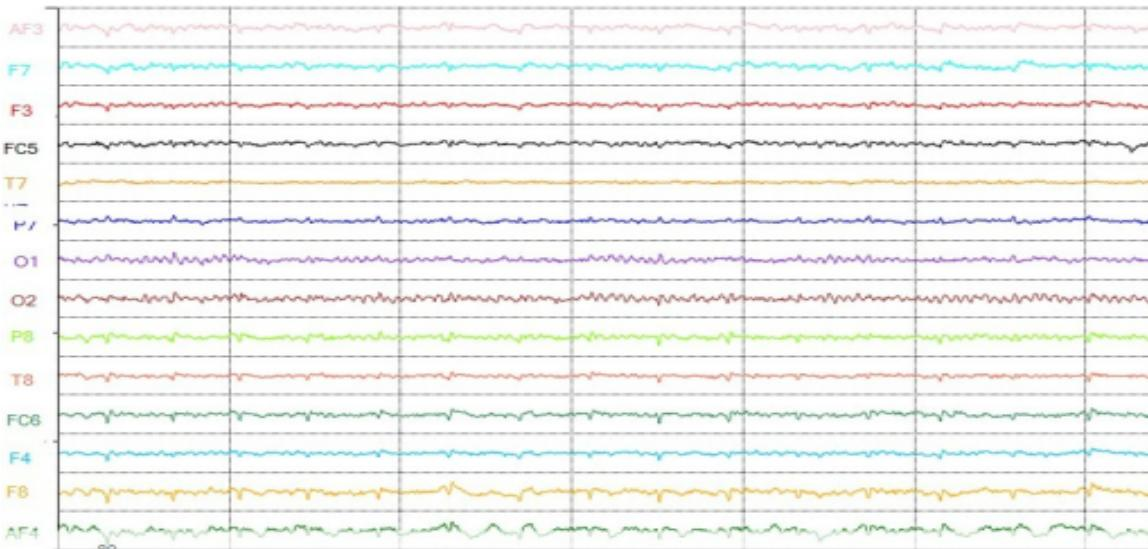

Magnitude (dB)



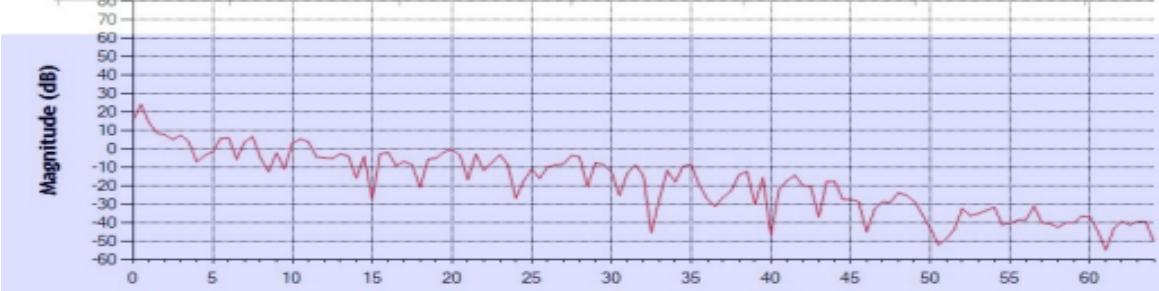

Level IV  
electroencephalography:  
Reduced alpha wave  
Occasional occurrence of wave  
low frequency slow.

Mapa Conceptual Copyright

Foundation's Mas i Manjon

<2009>

<http://www.fundacion-dr-jordi-mas.org>

*Dr. J. Mas Manjon*

